



江苏省医学会核医学分会

第十届影像学组线上读片讨论第55期

病例提供者：朱荣华

来源单位：淮安市第一人民医院

发布时间：2025年06月30日

临床病史

女性患者，76岁，一月前患者因腹部胀痛2月余入院，外院检查提示腹腔多发占位性病变,转移性病变不排除，本院检查提示左侧下颈部、左侧腋窝、肝门部、腹膜后、腹盆腔多发占位，左侧腋窝淋巴结术后病理提示恶性肿瘤，倾向转移瘤，现进一步检查了解全身状况。

2022-10-14 病理结果



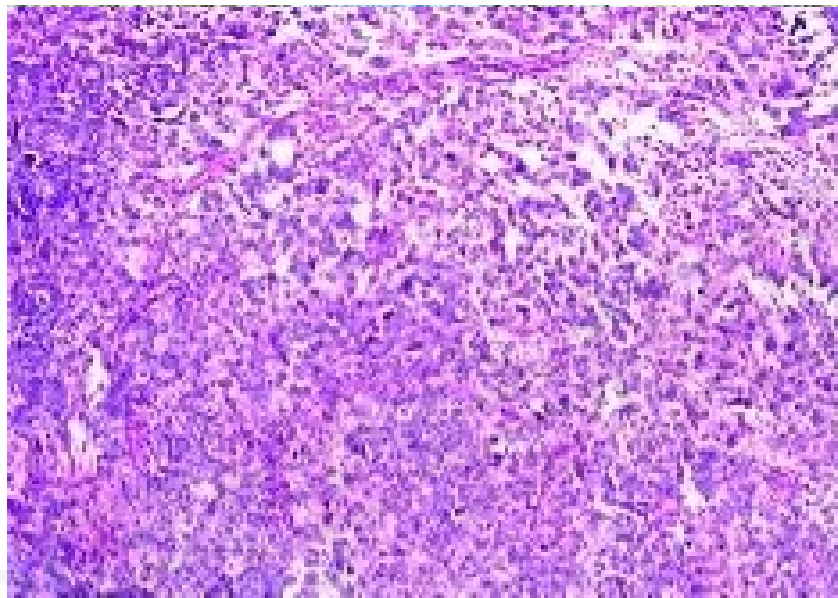

病理诊断：

（左侧腋窝淋巴结）镜下多个淋巴结内见异型细胞片巢状排列，细胞有异型，可见核分裂，瘤细胞内见大核仁，考虑恶性肿瘤，倾向转移癌，建议临床全身寻找原发灶。

注：建议来院免组进一步明确肿瘤起源。

2022-11-01实验室检查

NO.	编码	名称	结果	修
01	AFP	甲胎蛋白(AFP)	2.68	
02	CA125	糖类抗原(CA125)	147.00	
03	CA153	糖类抗原(CA153)	46.50	
04	CA199	糖类抗原(CA199)	<2.000	
05	CA50	糖类抗原(CA50)	0.50	
06	CA72-4	糖类抗原(CA72-4)	23.90	
07	CEA	癌胚抗原(CEA)	0.93	

报告 未打印

2022-11-01 PET/CT

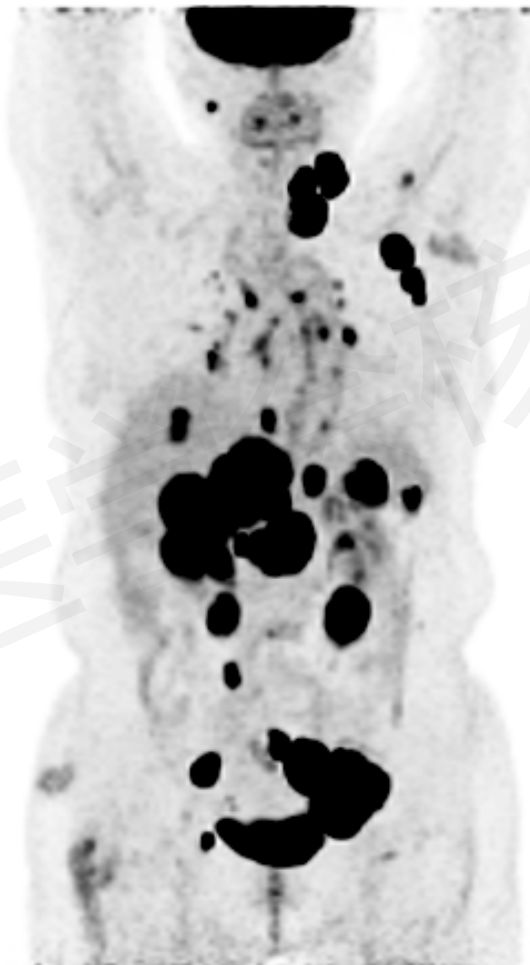

2022-11-01 PET/CT



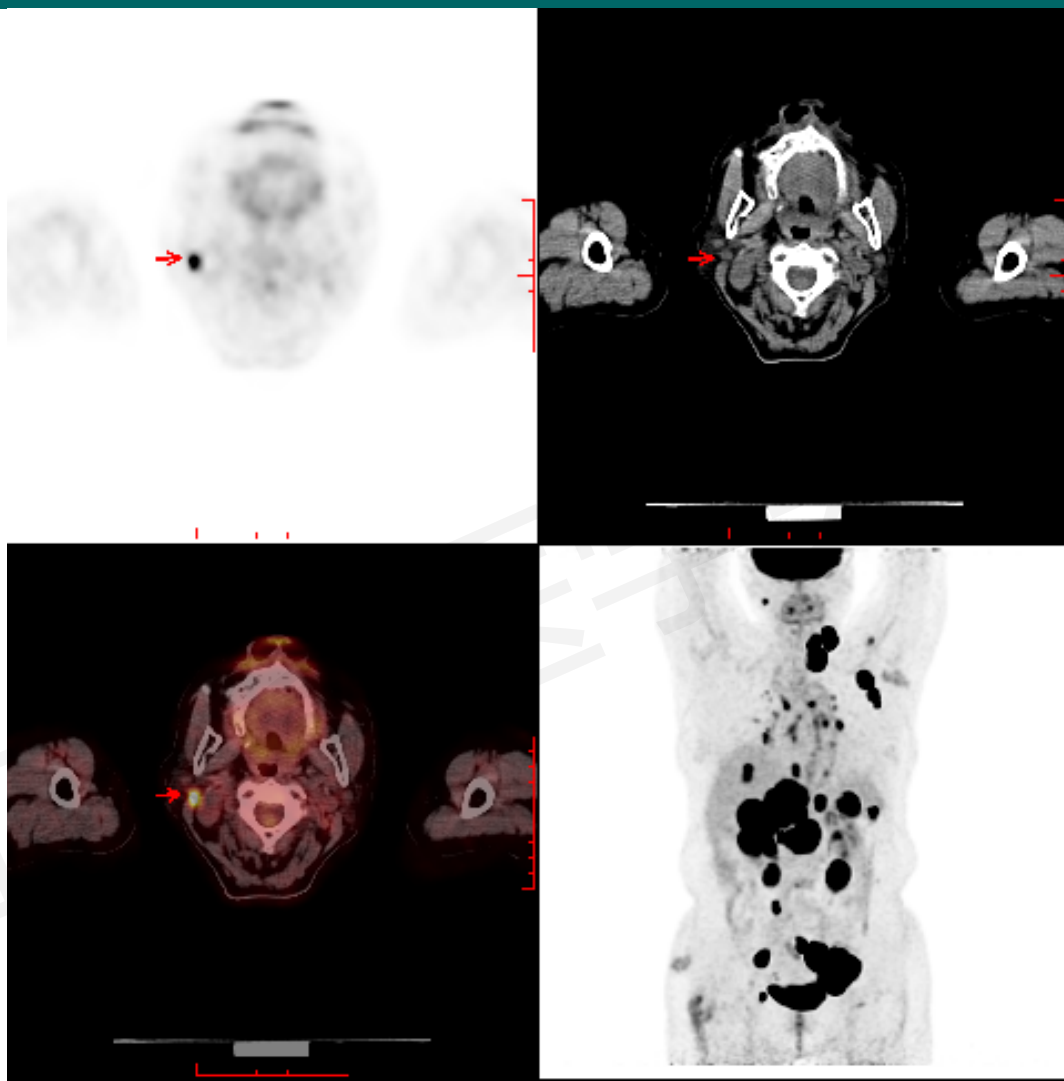

SUVmax值: 11.26

2022-11-01 PET/CT



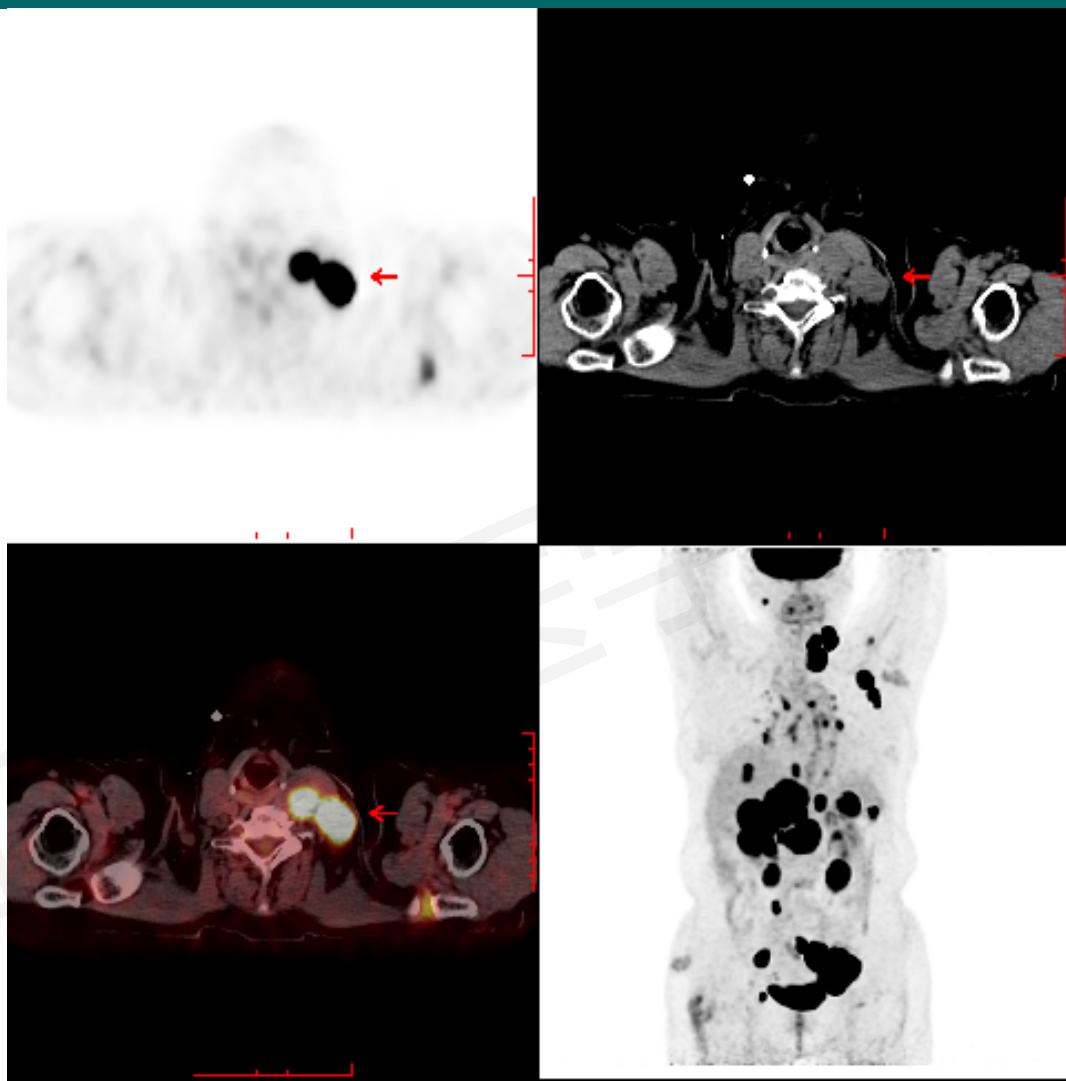

SUVmax值: 35.51

2022-11-01 PET/CT



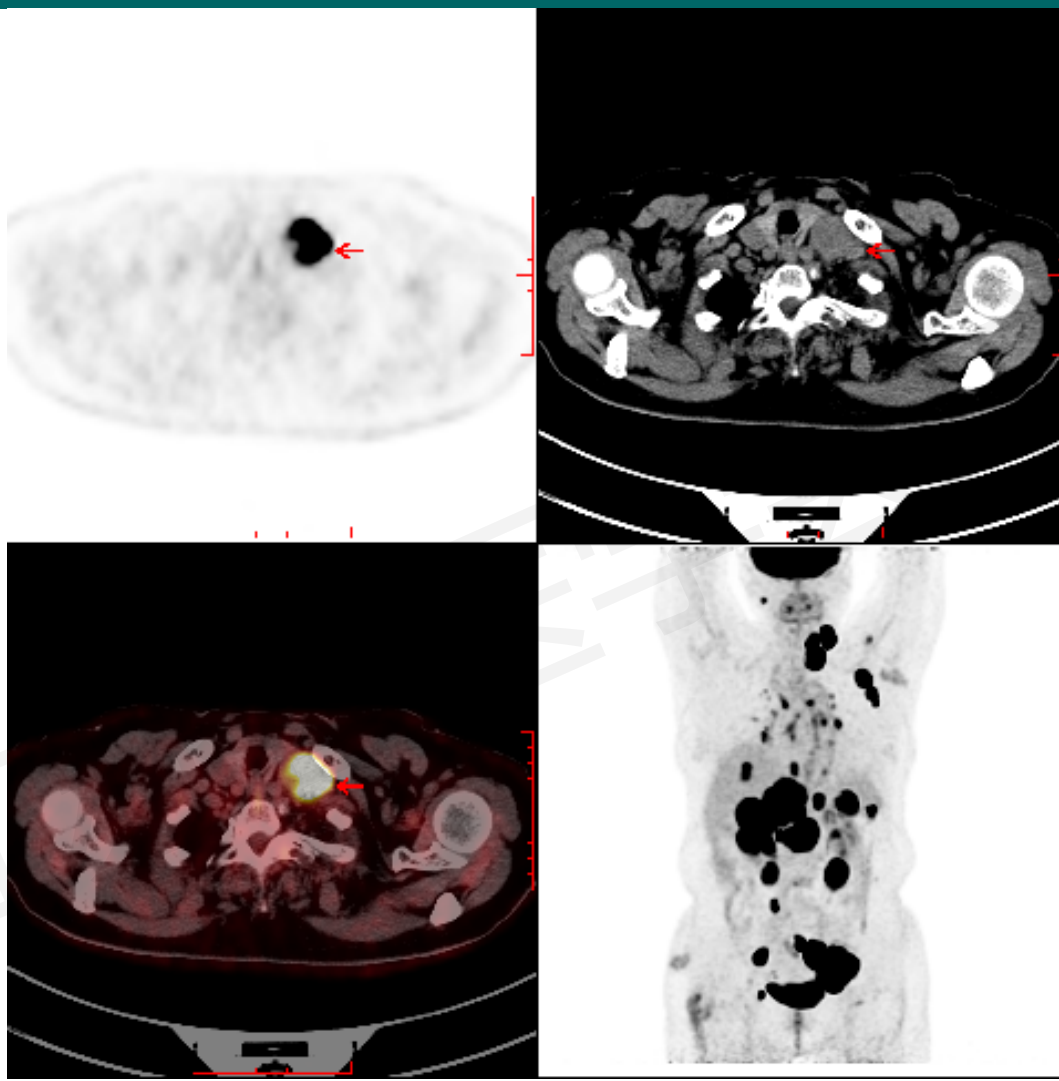

SUVmax值: 27.06

2022-11-01 PET/CT



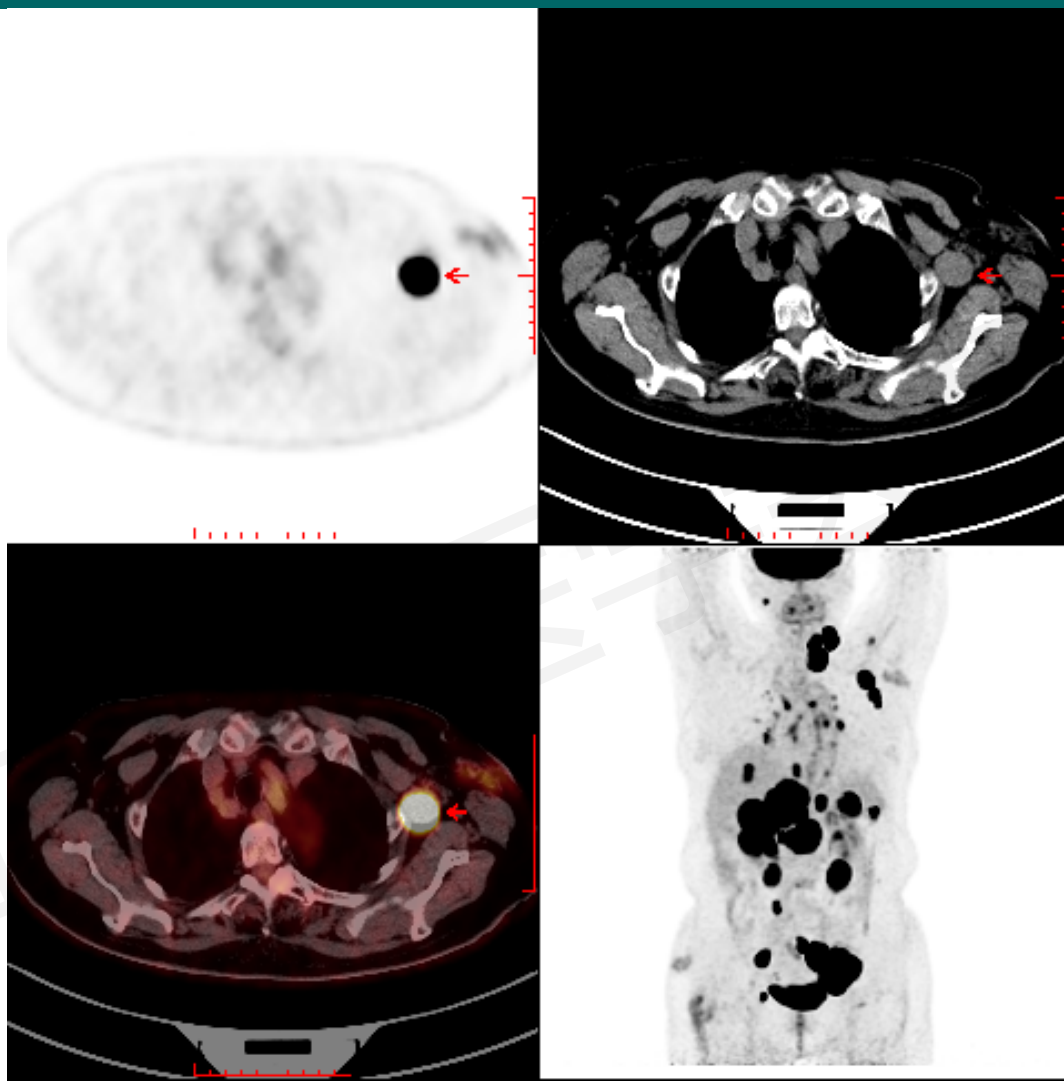

SUVmax值: 26.24

2022-11-01 PET/CT



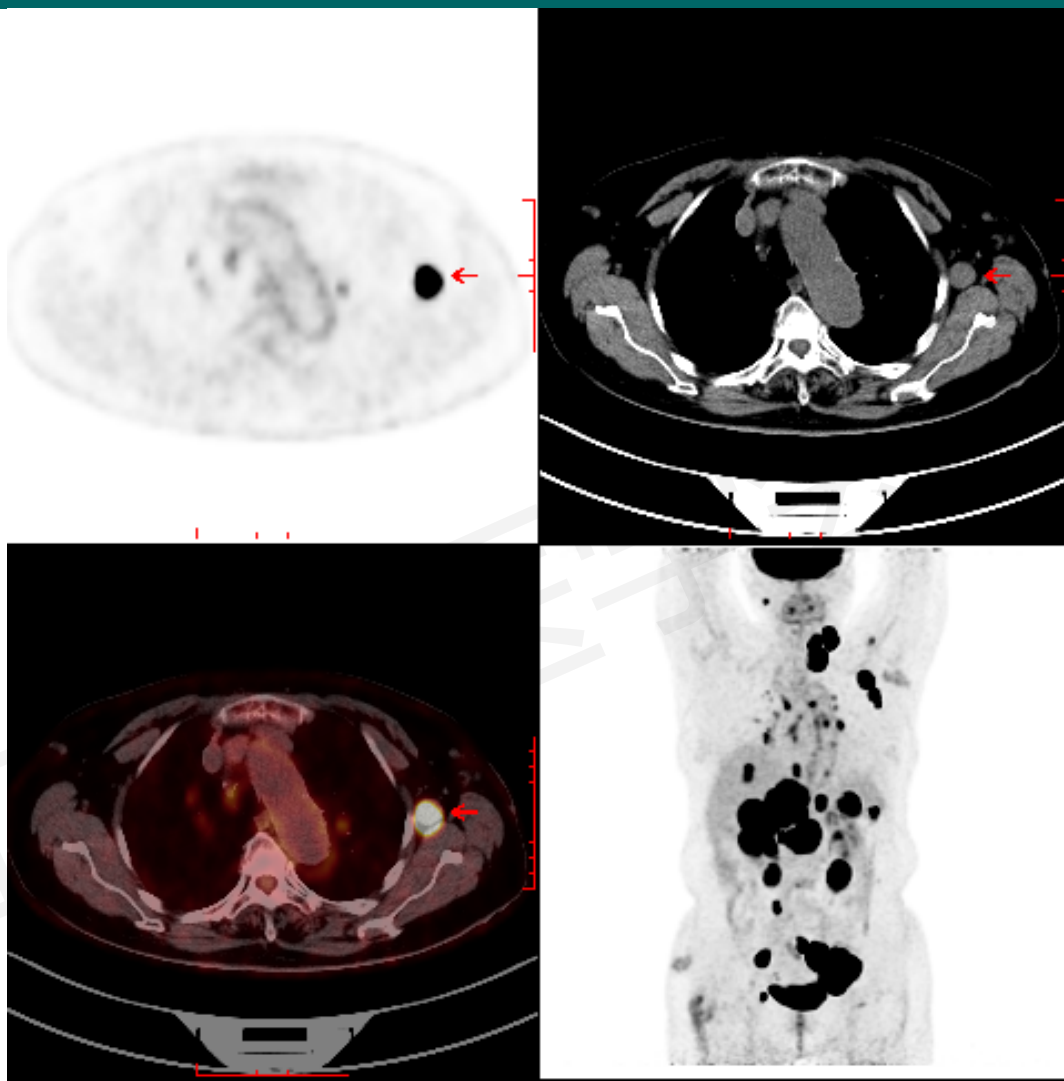

SUVmax值: 27.79

2022-11-01 PET/CT



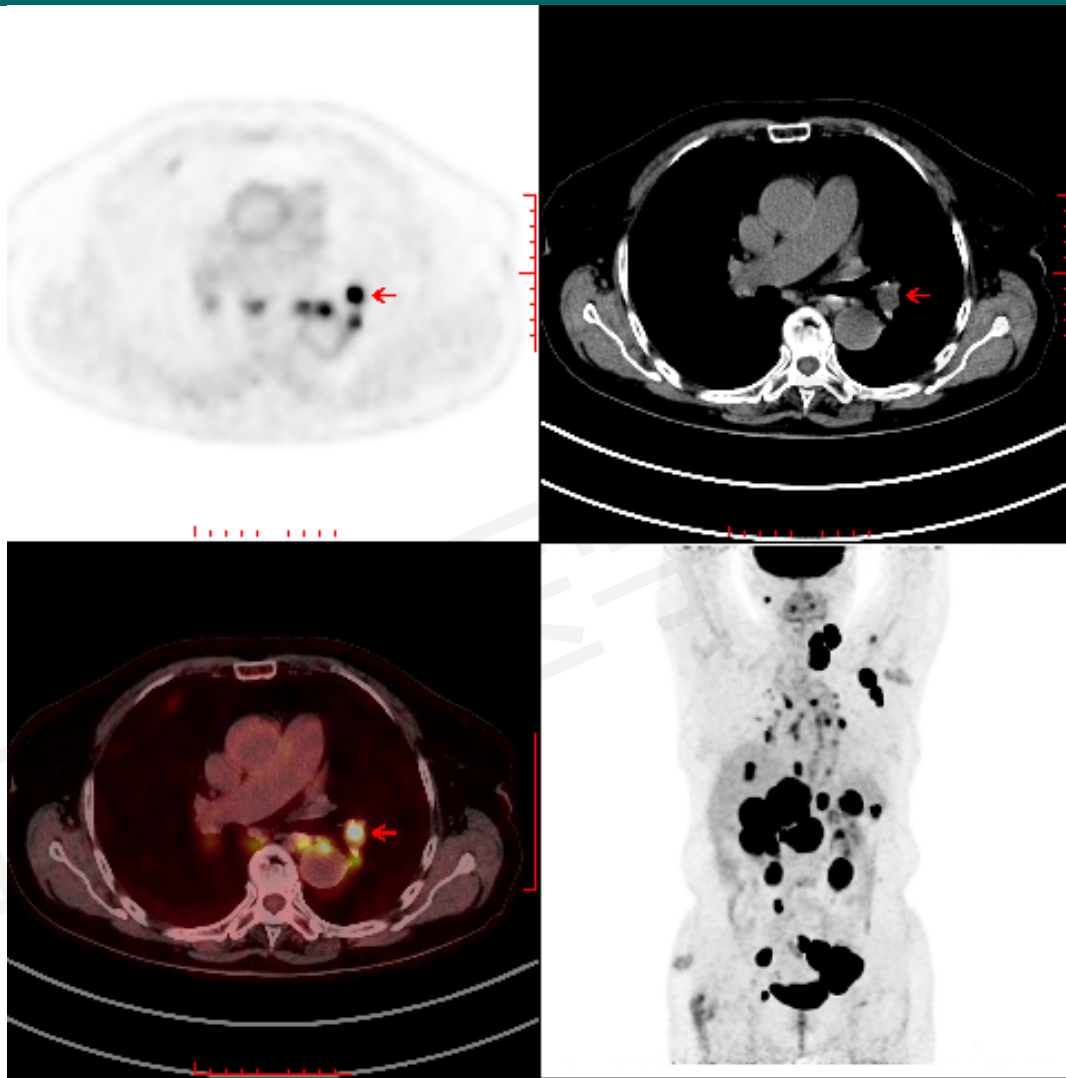

SUVmax值: 11.32

2022-11-01 PET/CT



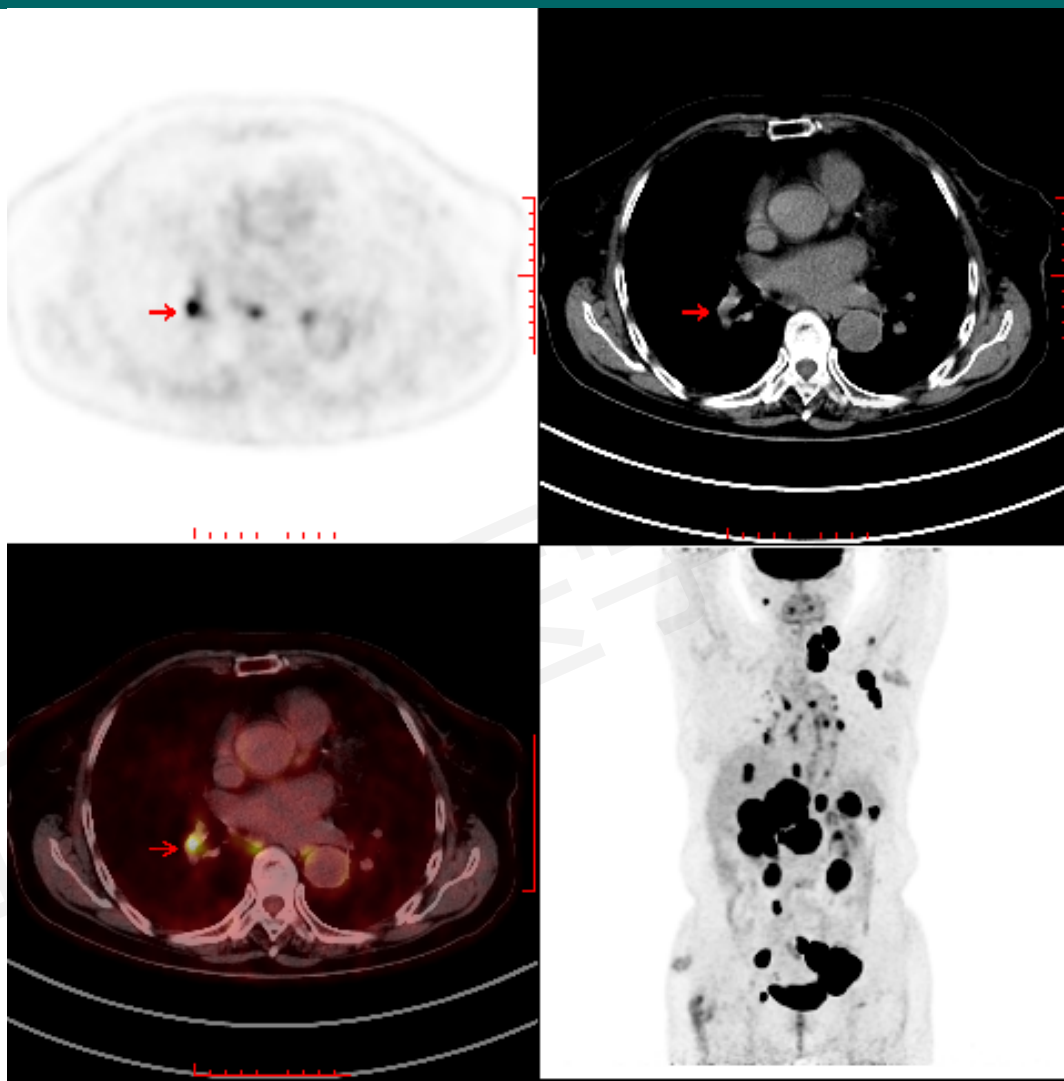

SUVmax值: 8.99

2022-11-01 PET/CT



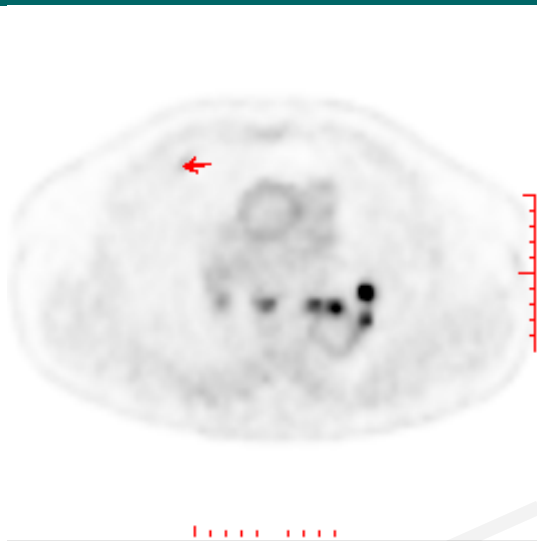

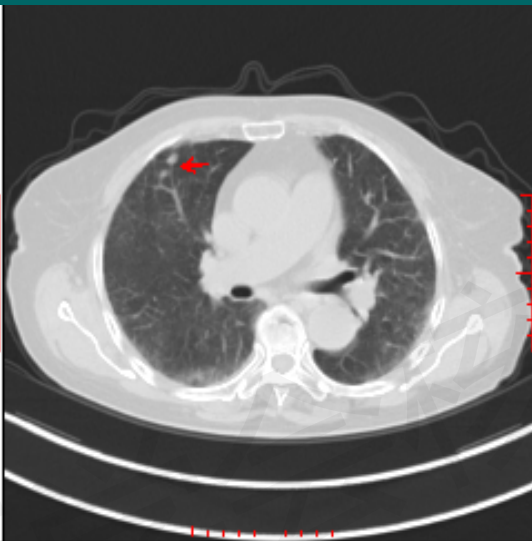

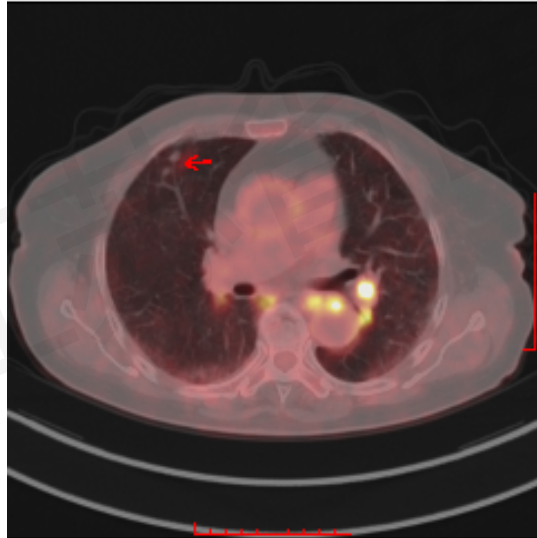

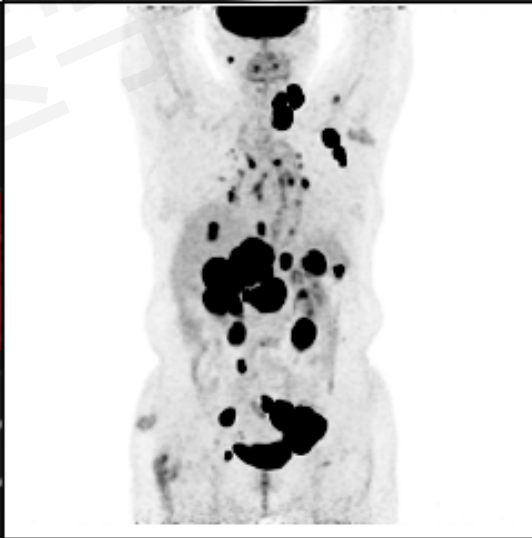

SUVmax值: 3.54

2022-11-01 PET/CT



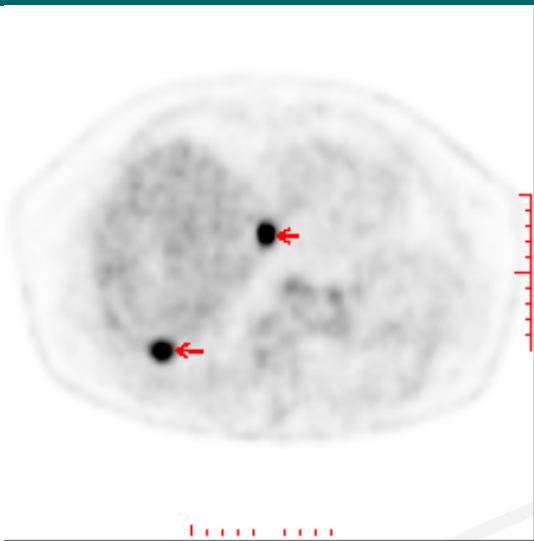

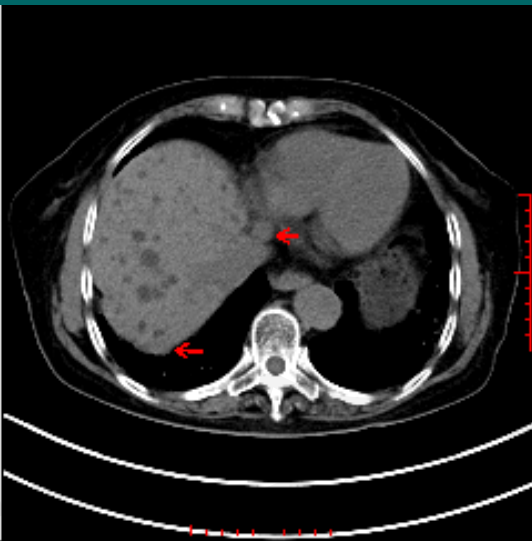

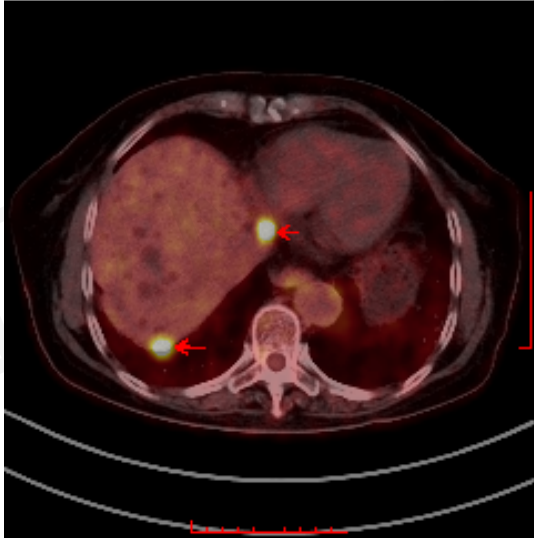

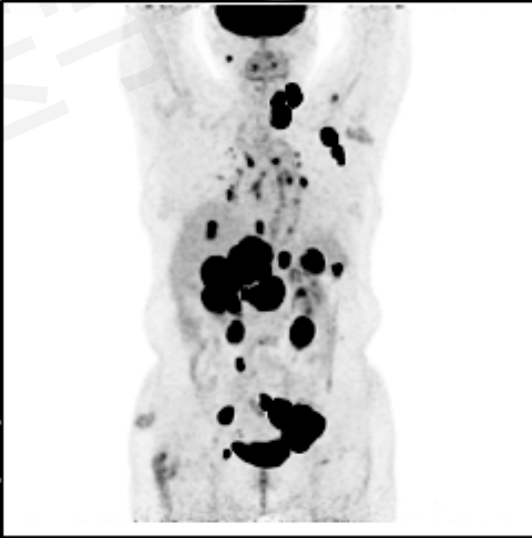

SUVmax值: 15.59

2022-11-01 PET/CT



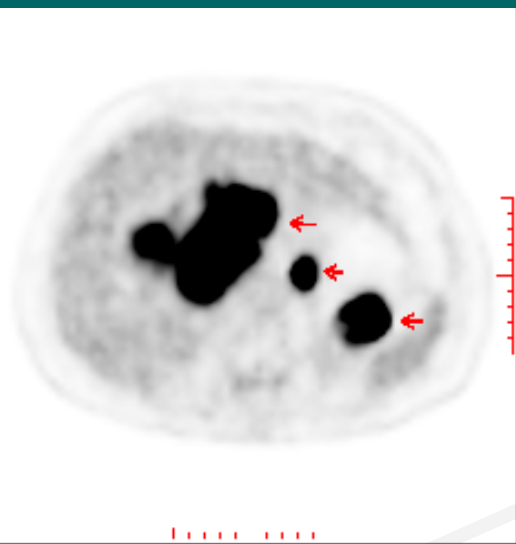

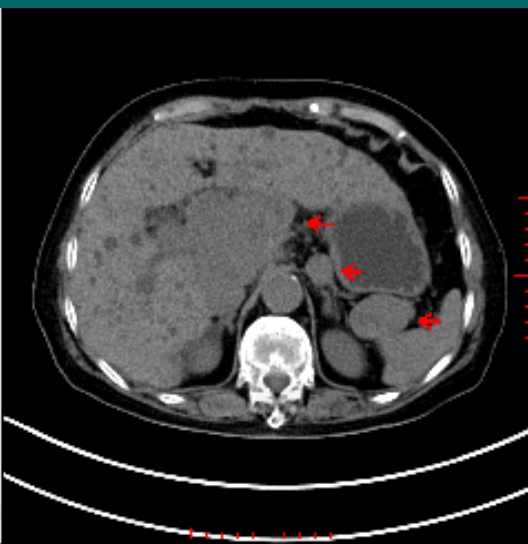

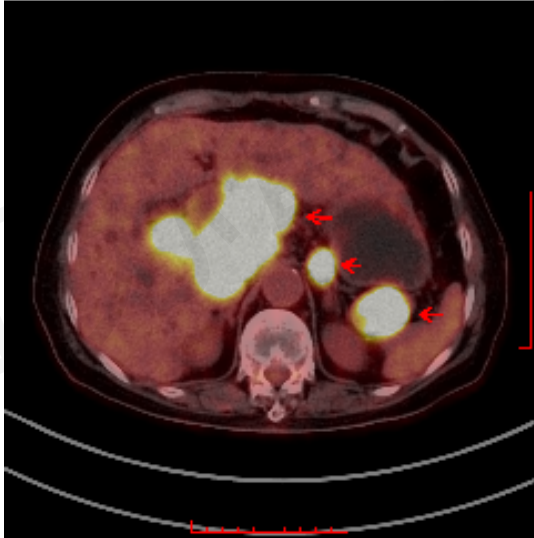

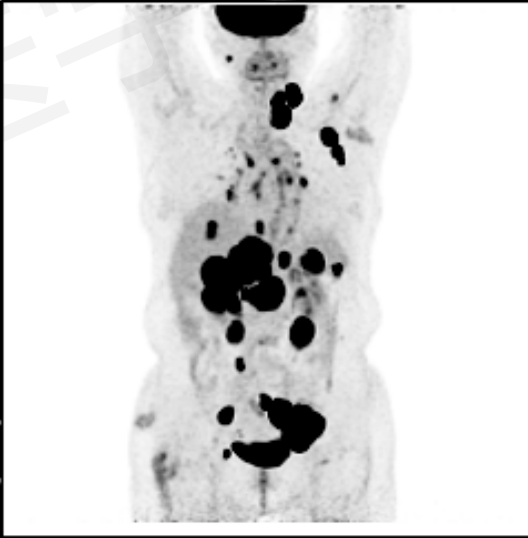

SUVmax值: 32.42

2022-11-01 PET/CT



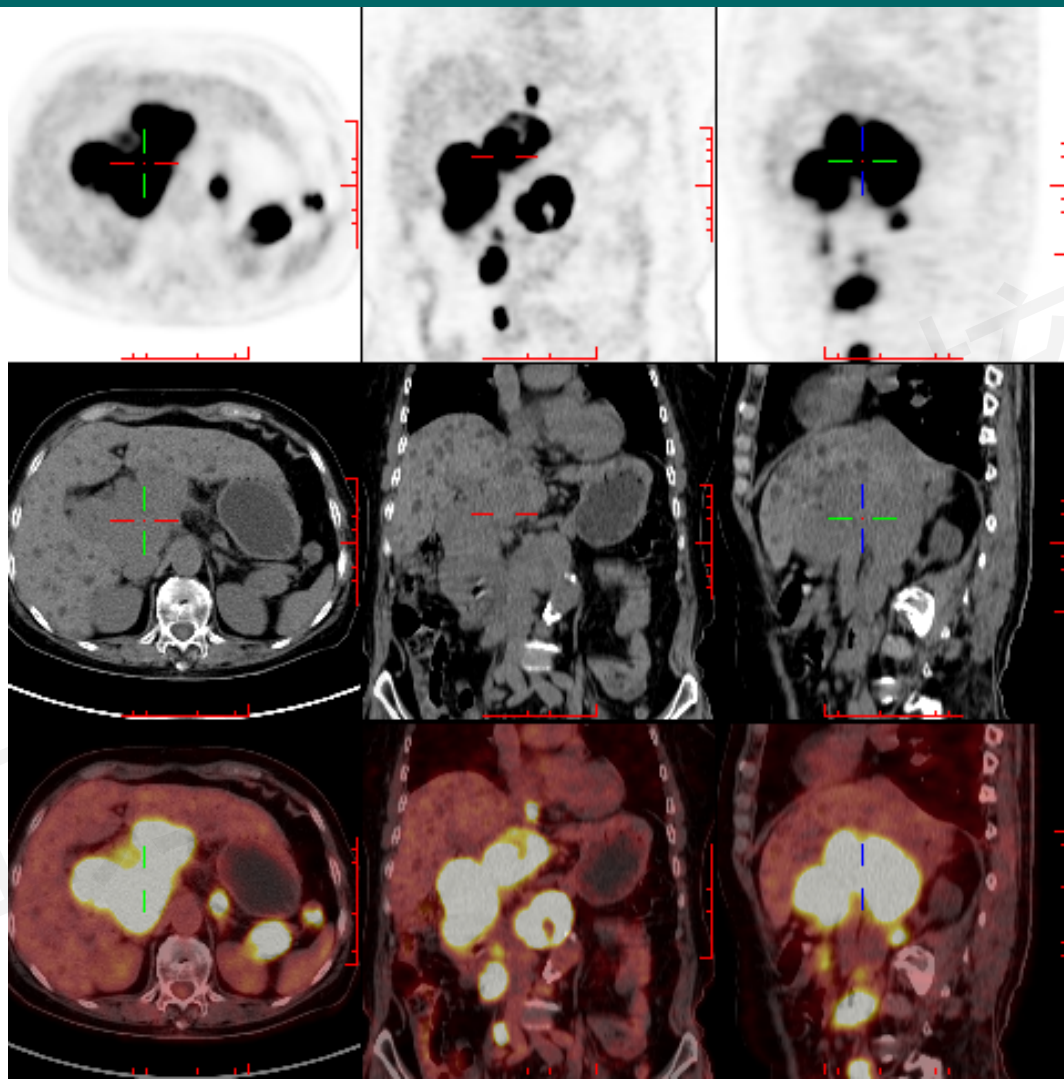

SUVmax值: 32.42

2022-11-01 PET/CT



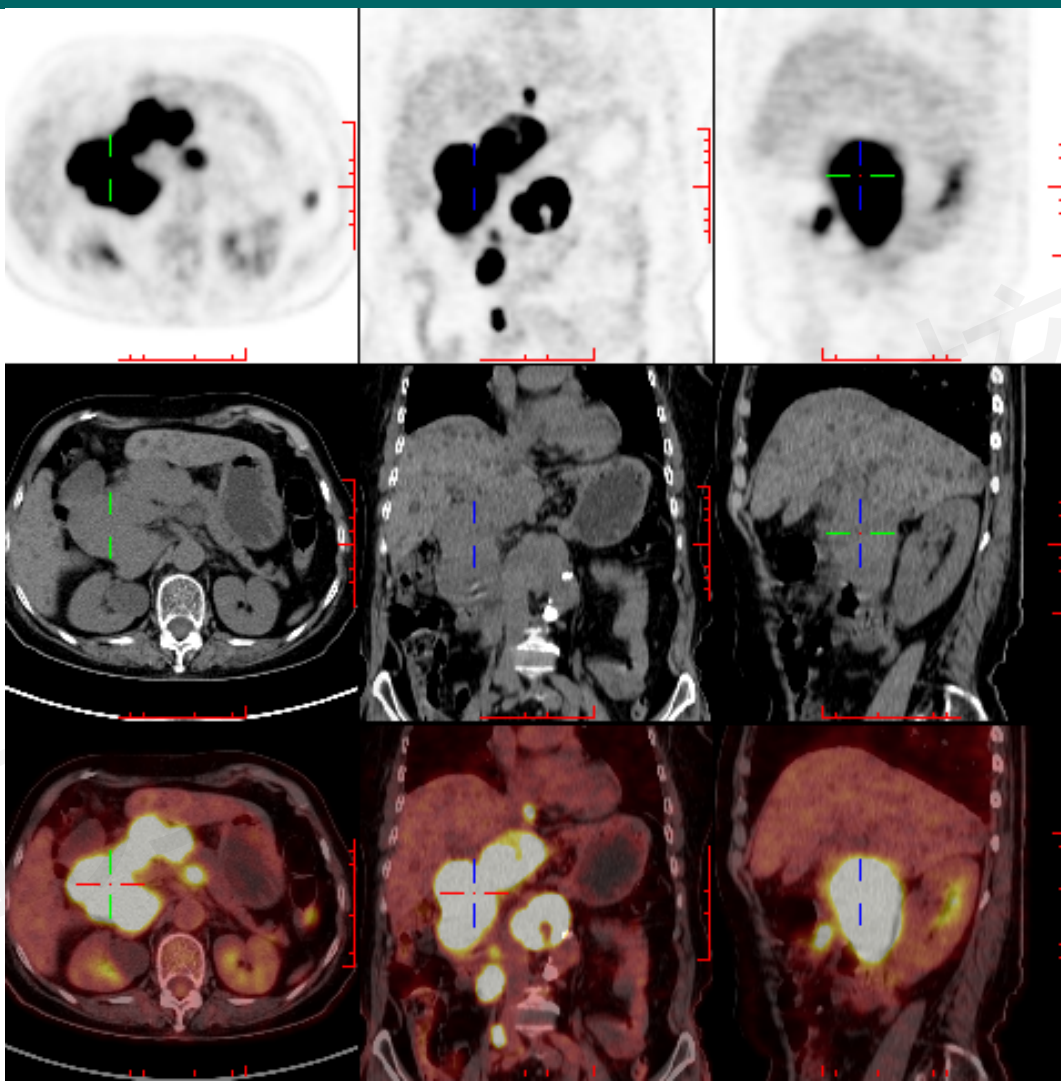

SUVmax值: 32.42

2022-11-01 PET/CT



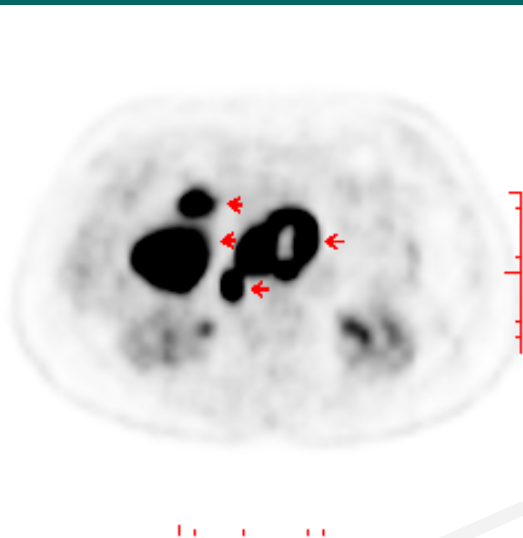

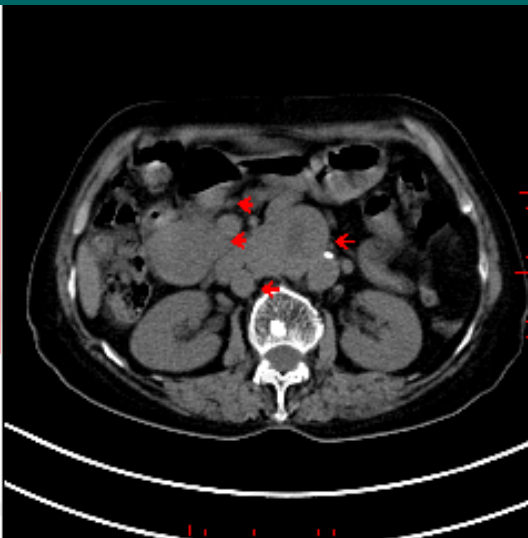

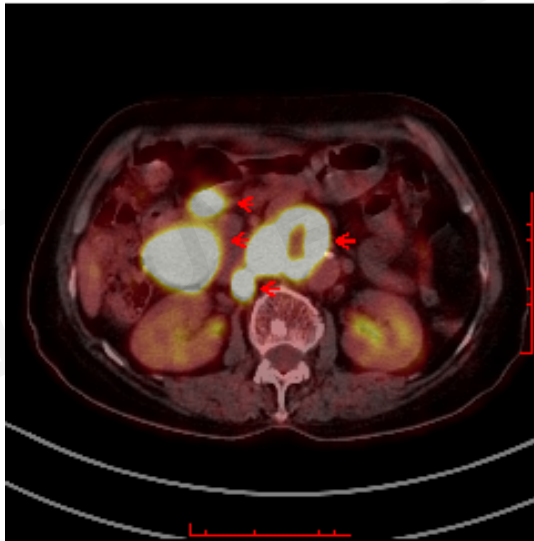

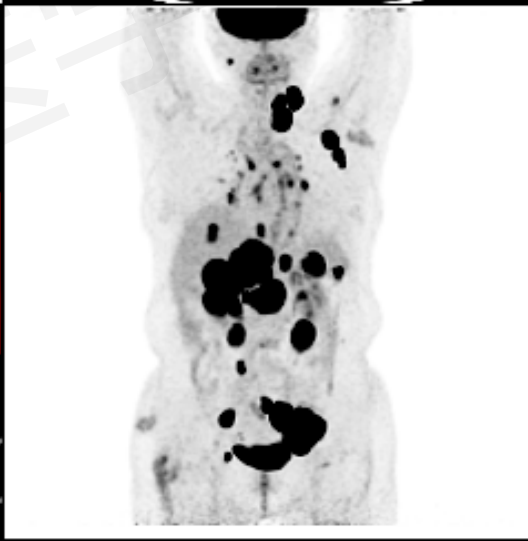

SUVmax值: 34.16

2022-11-01 PET/CT



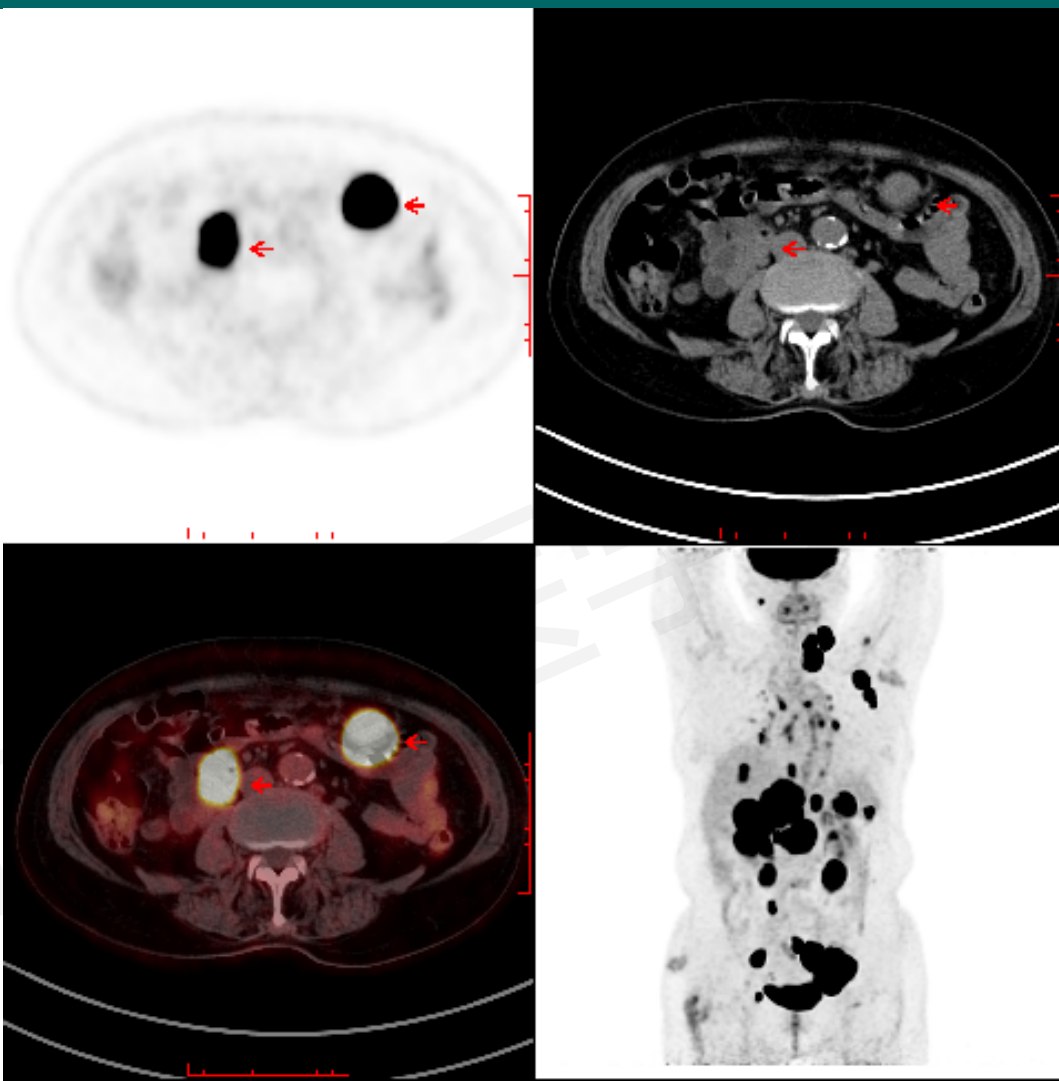

SUVmax值: 26.86

2022-11-01 PET/CT



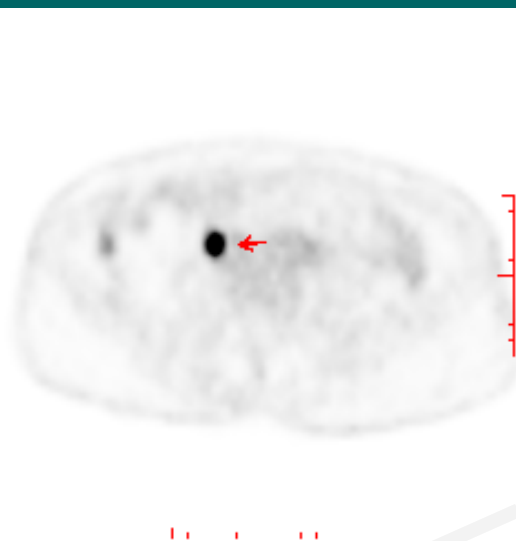

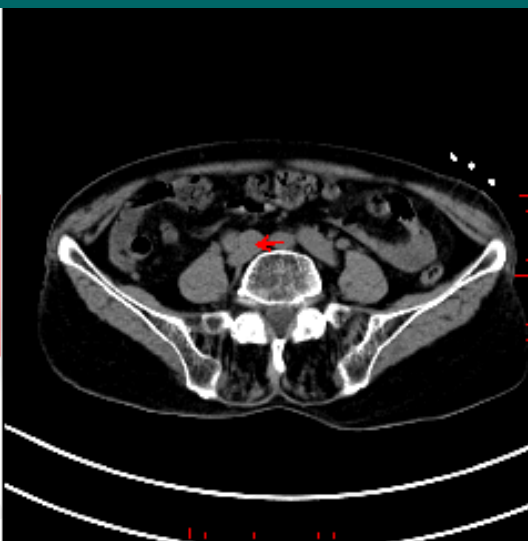

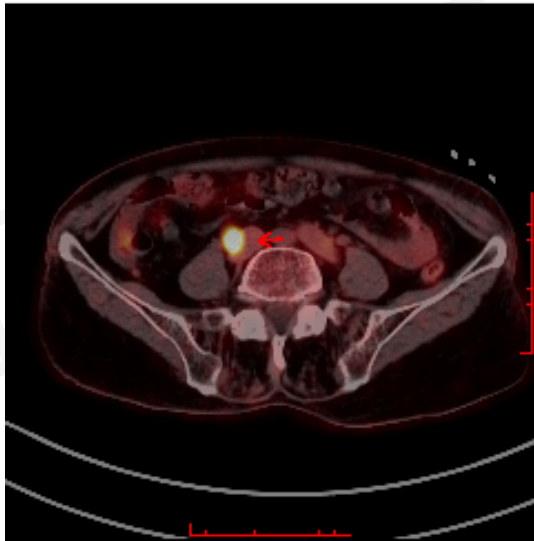

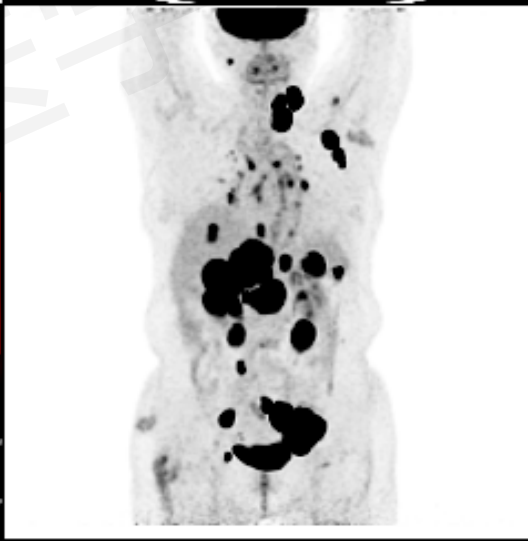

SUVmax值: 21.02

2022-11-01 PET/CT



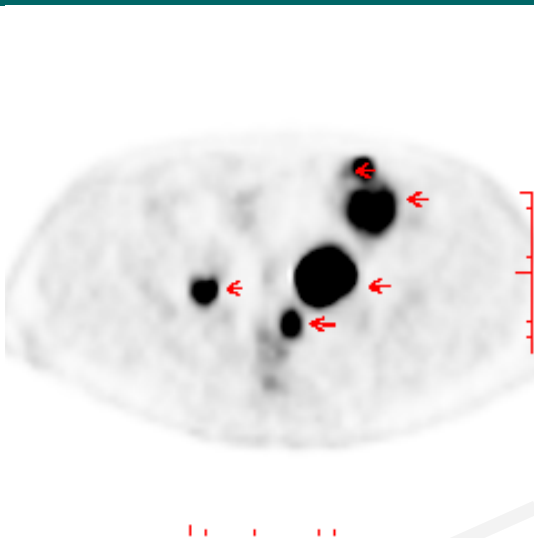

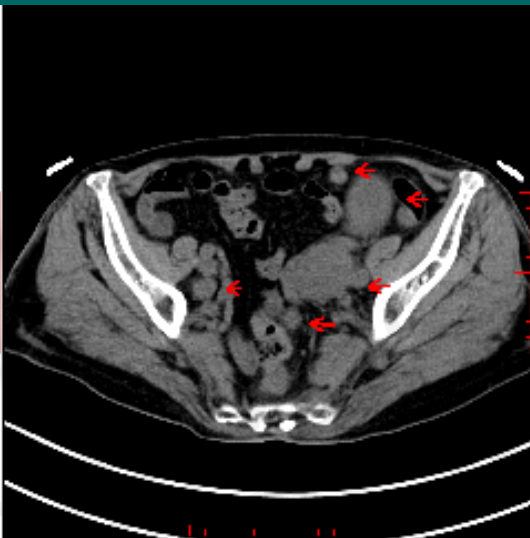

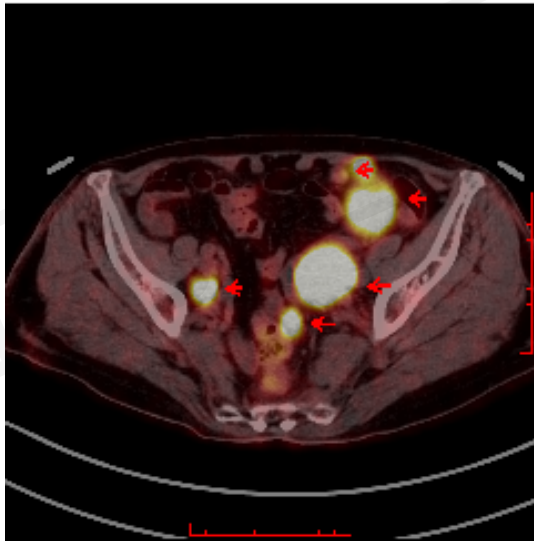

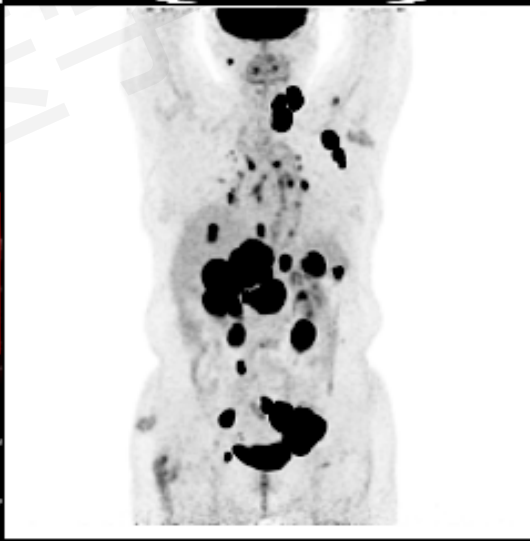

SUVmax值: 31.63

2022-11-01 PET/CT



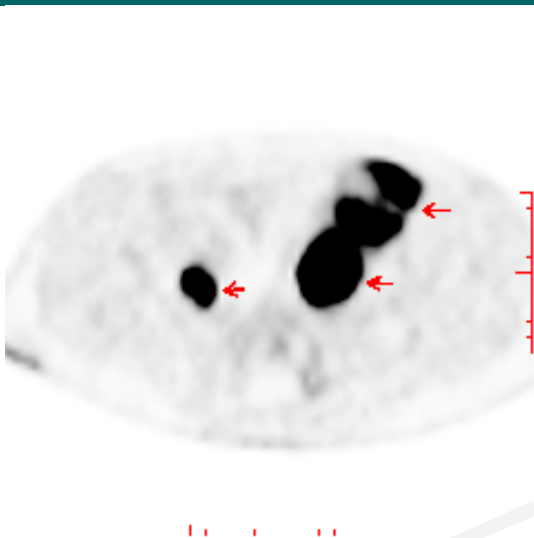

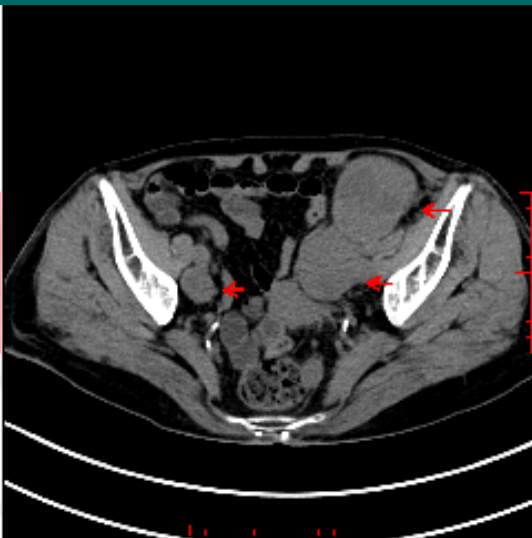

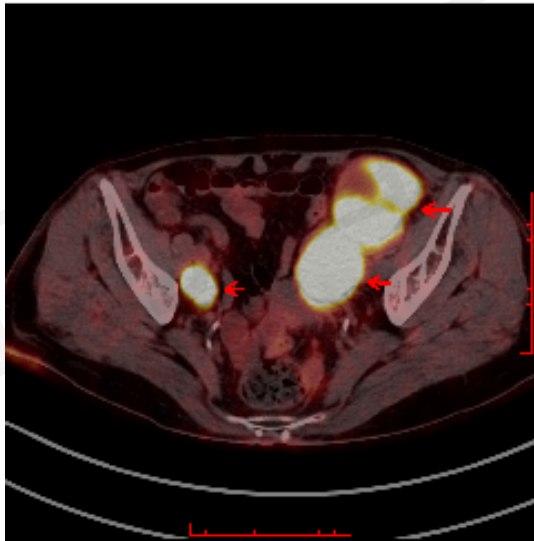

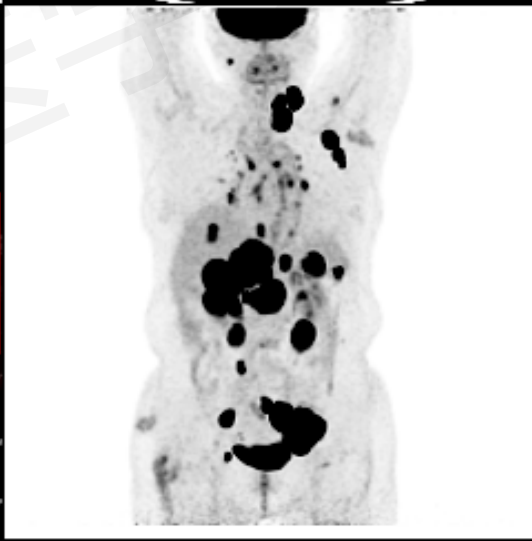

SUVmax值: 30.45

2022-11-01 PET/CT



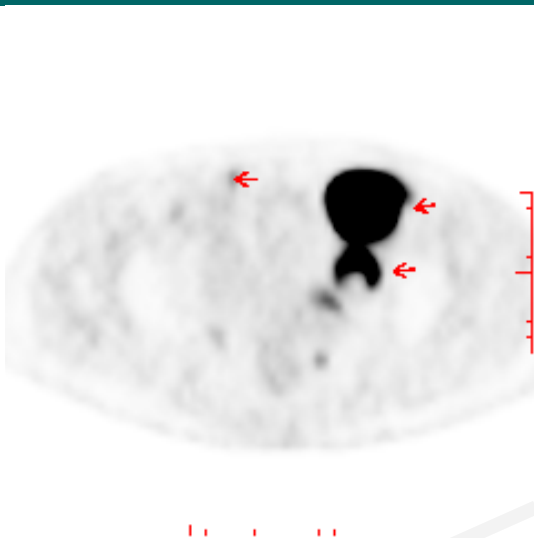

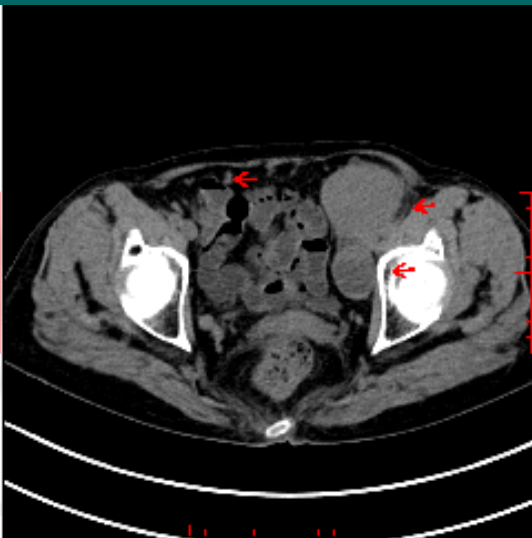

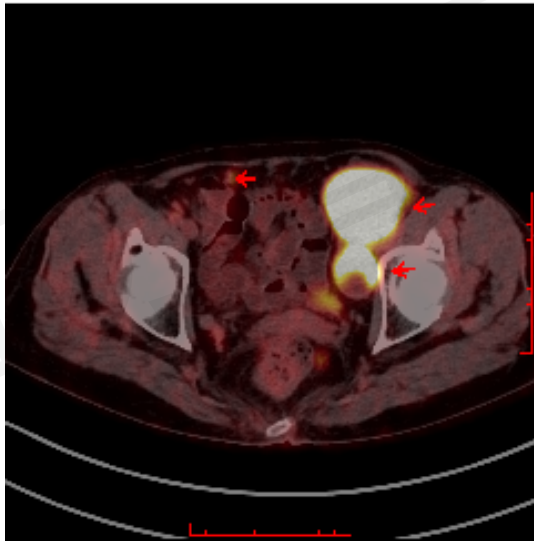

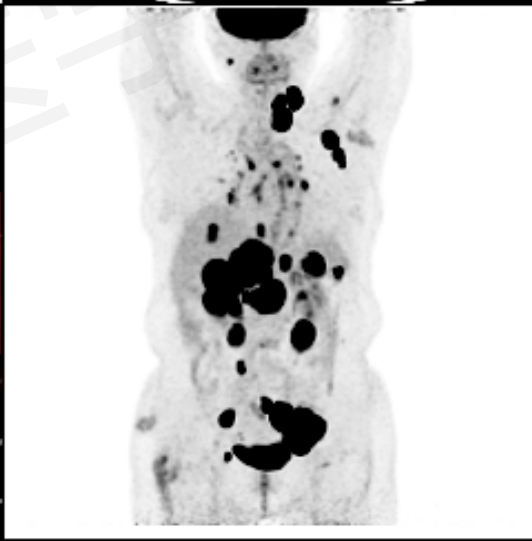

SUVmax值: 30.45

2022-11-01 PET/CT



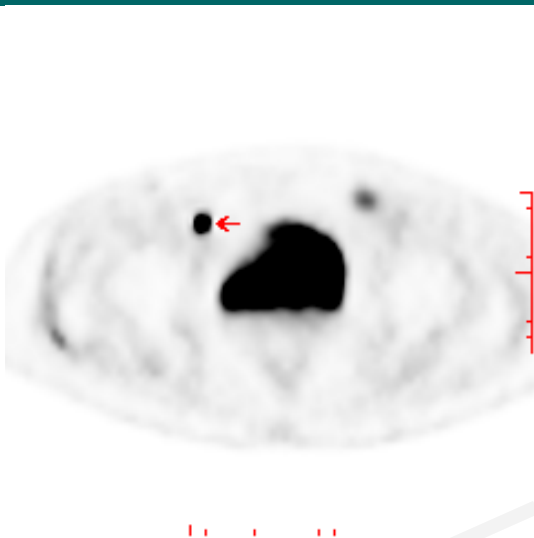

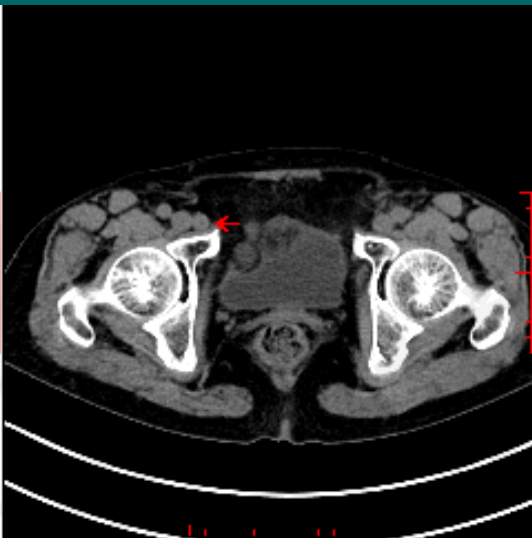

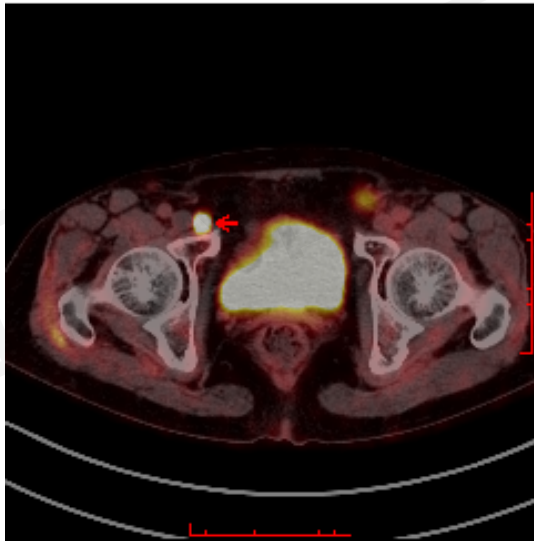

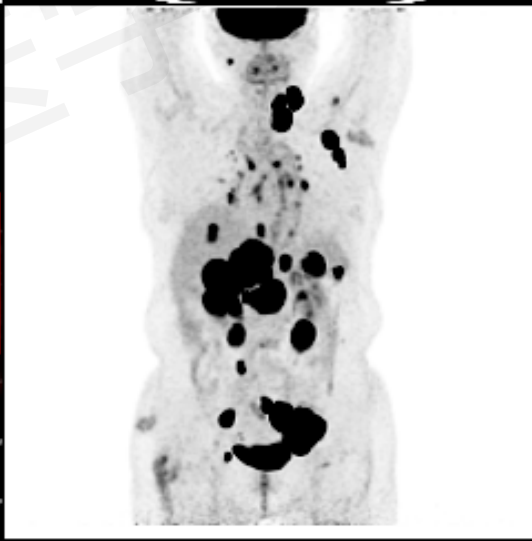

SUVmax值: 24.49

2022-11-03 超声



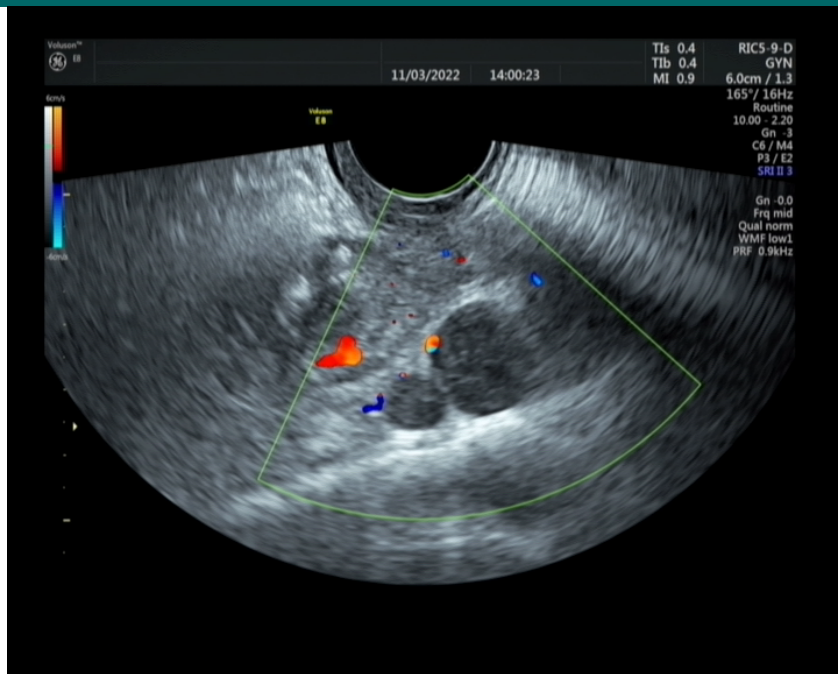

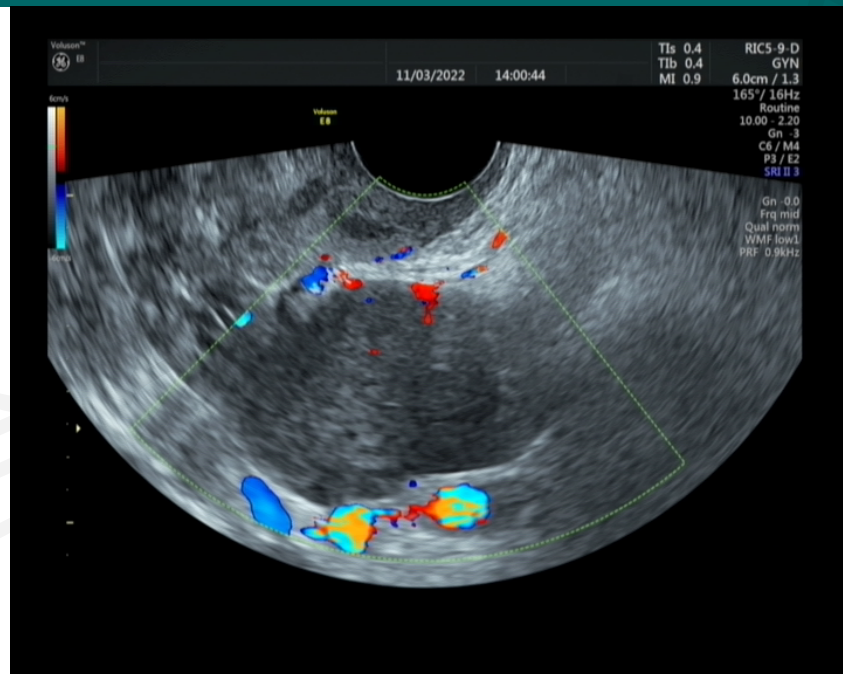

描述:

盆腔见多发包块，大者约 17 mm×16 mm（形态规则，内低回声，边界清楚），45 mm×34 mm（形态规则，内低回声，边界清楚），35 mm×30 mm（形态规则，内部分无回声，部分低回声，边界清楚），CDFI：周围及实性成分探及点状彩色血流信号。双侧卵巢显示不清。

结论:

盆腔多发实性、囊实性包块，请结合临床。

您的诊断？



作者简介



病例提供

朱荣华 主治医师

淮安市第一人民医院核医学科