



江苏省医学会核医学分会

第十届影像学组线上读片讨论第42期

病例提供者：徐杰

来源单位：南京医科大学第二附属医院

发布时间：2025年03月24日

临床病史

- 男，72岁
- 主诉：排便困难3月
- 现病史：患者3月前无明显诱因出现排便困难，量少，排便时肛门疼痛，于外院行肠超声检查示：膀胱后方乙状结肠肠壁增厚伴内部血流丰富（考虑乙状结肠Ca），患者无呕吐及黑便，食纳可，睡眠一般，近1年体重下降2.5kg
- 实验室检查无特殊

影像学检查



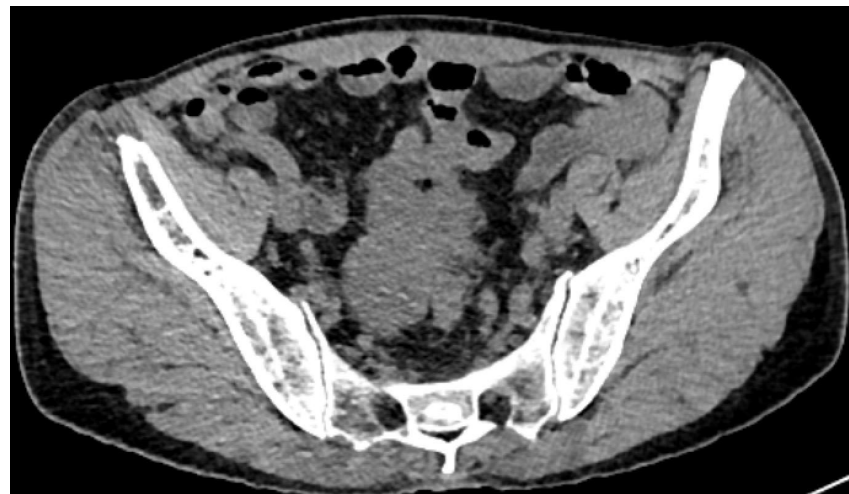

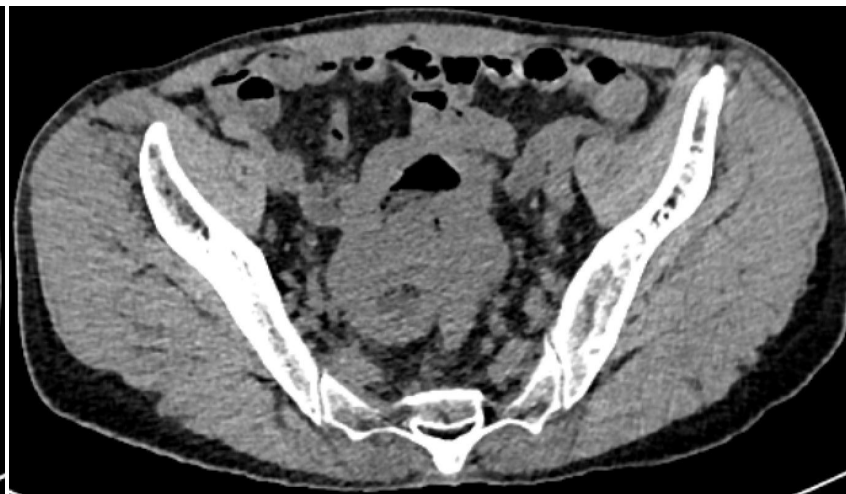

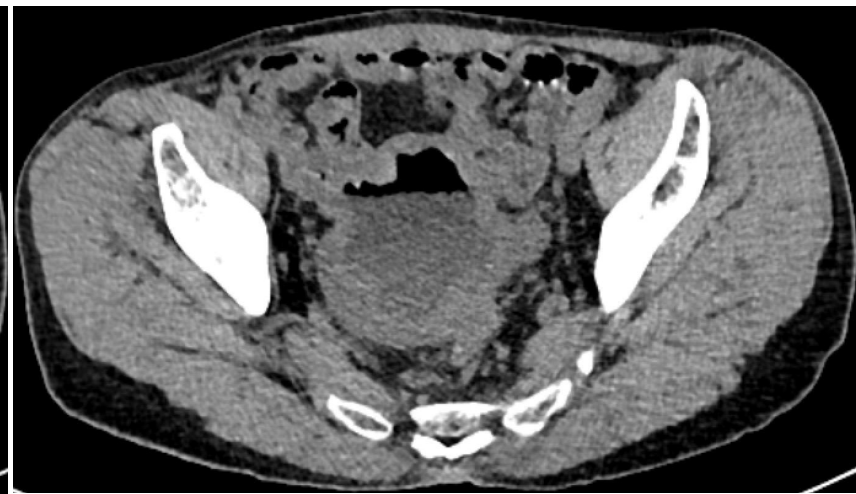

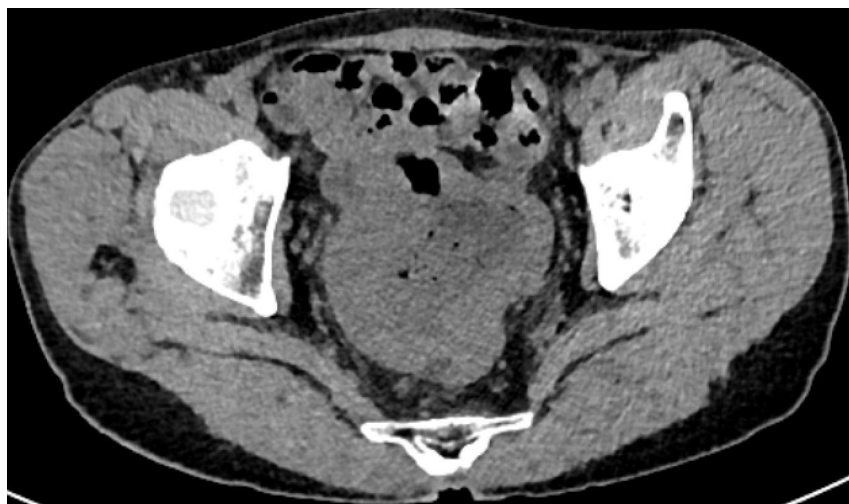

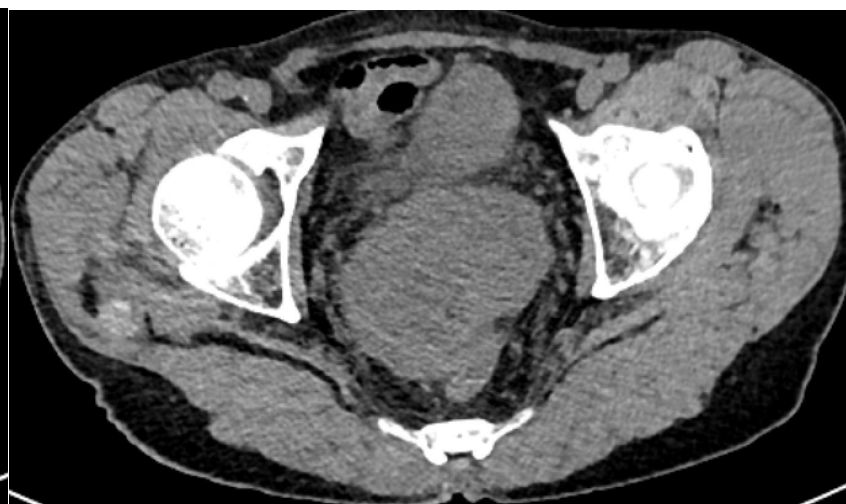

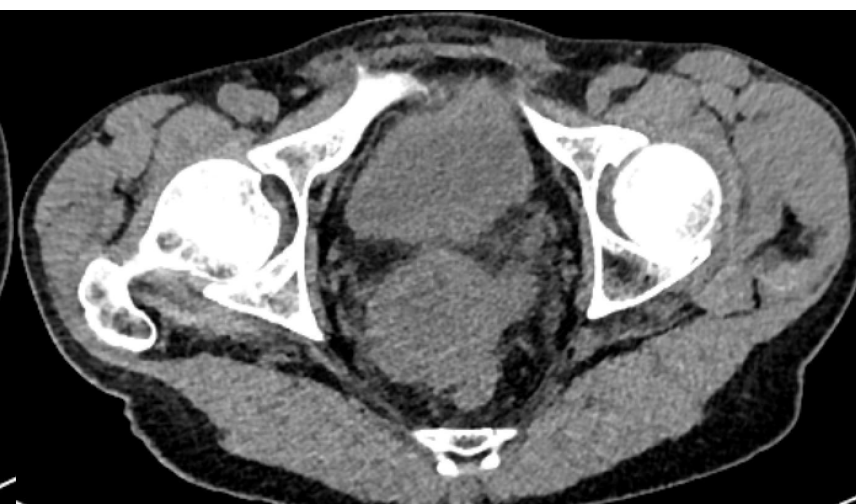

影像学检查



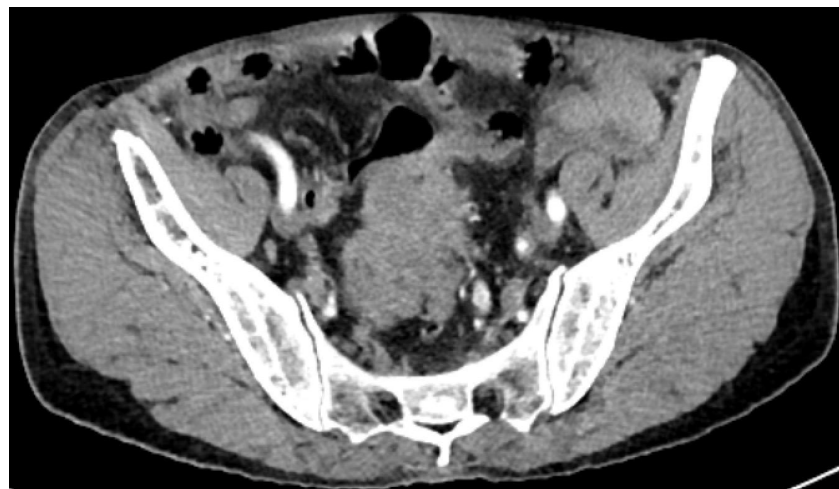

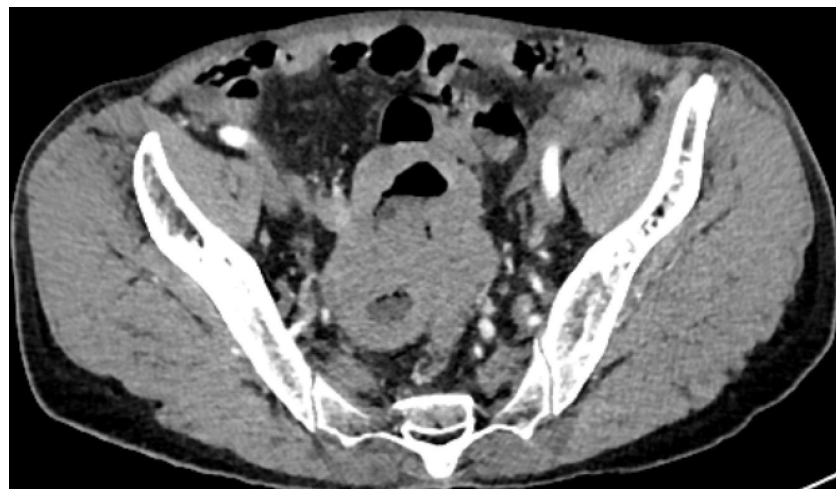

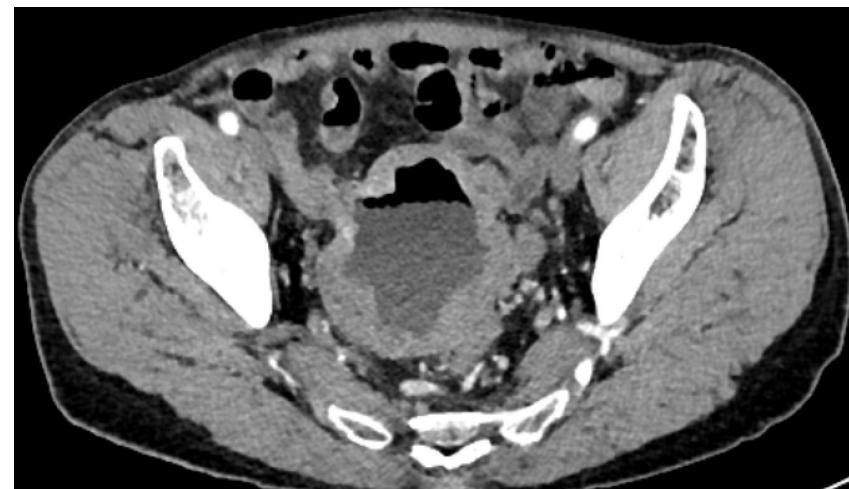

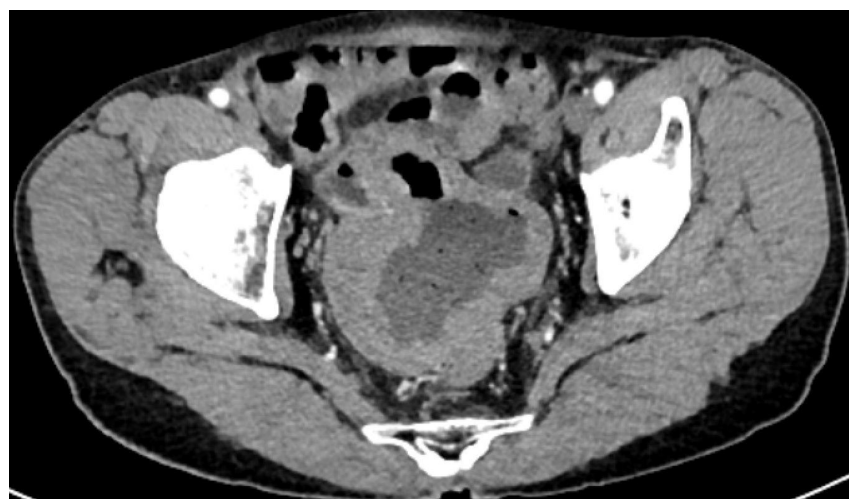

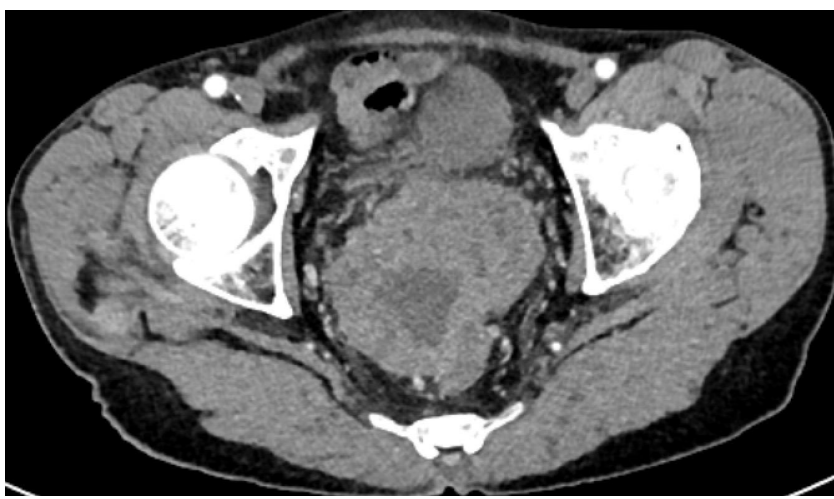

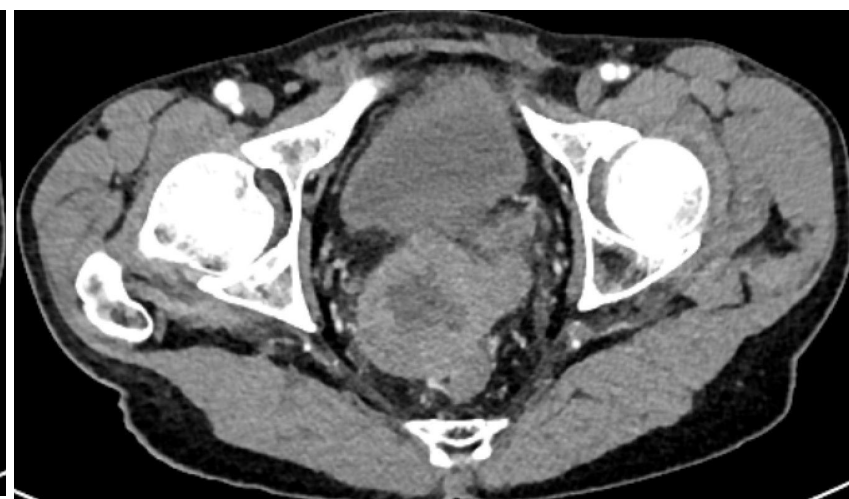

影像学检查



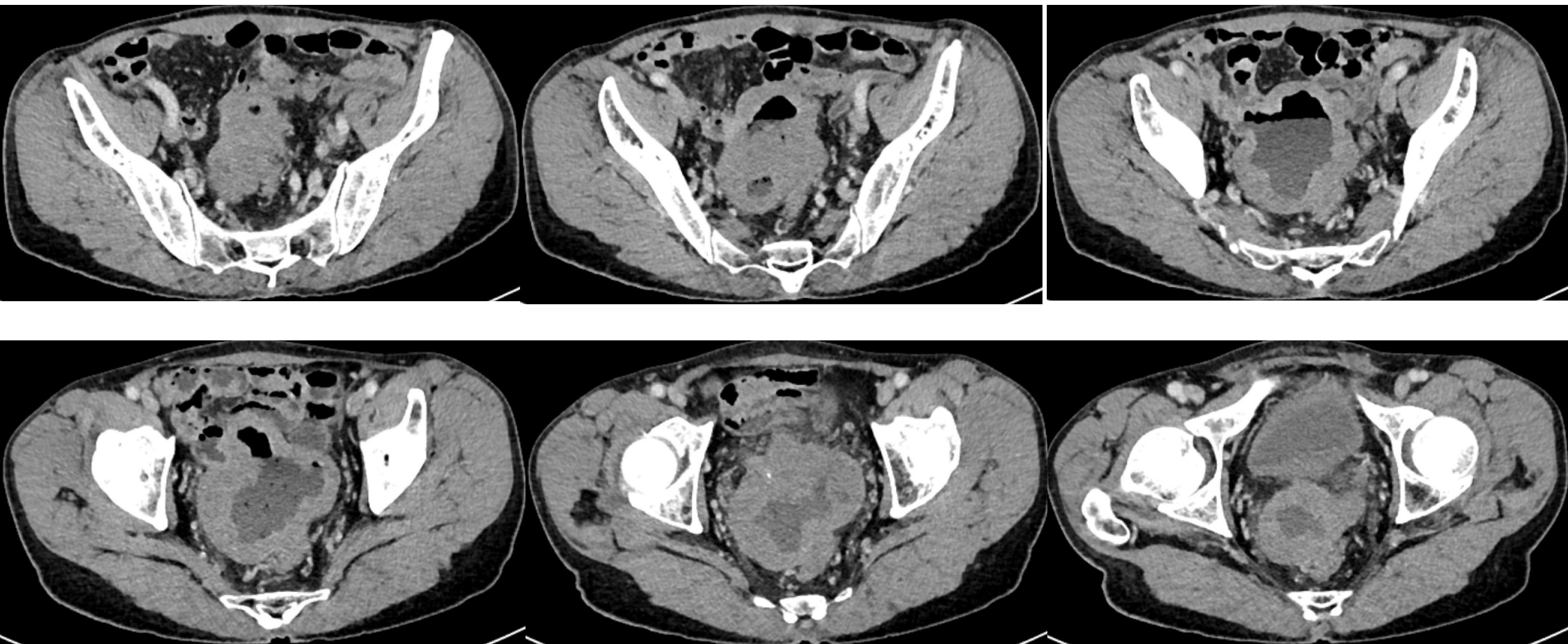

影像学检查



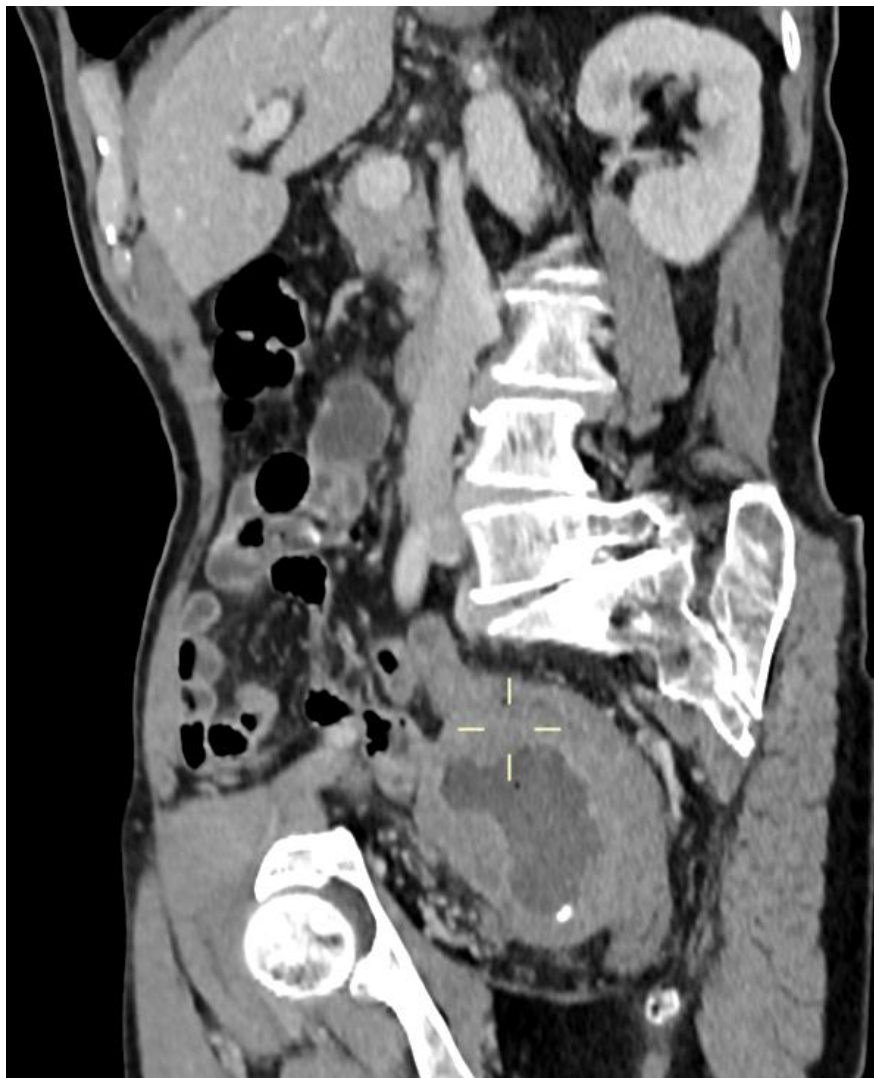

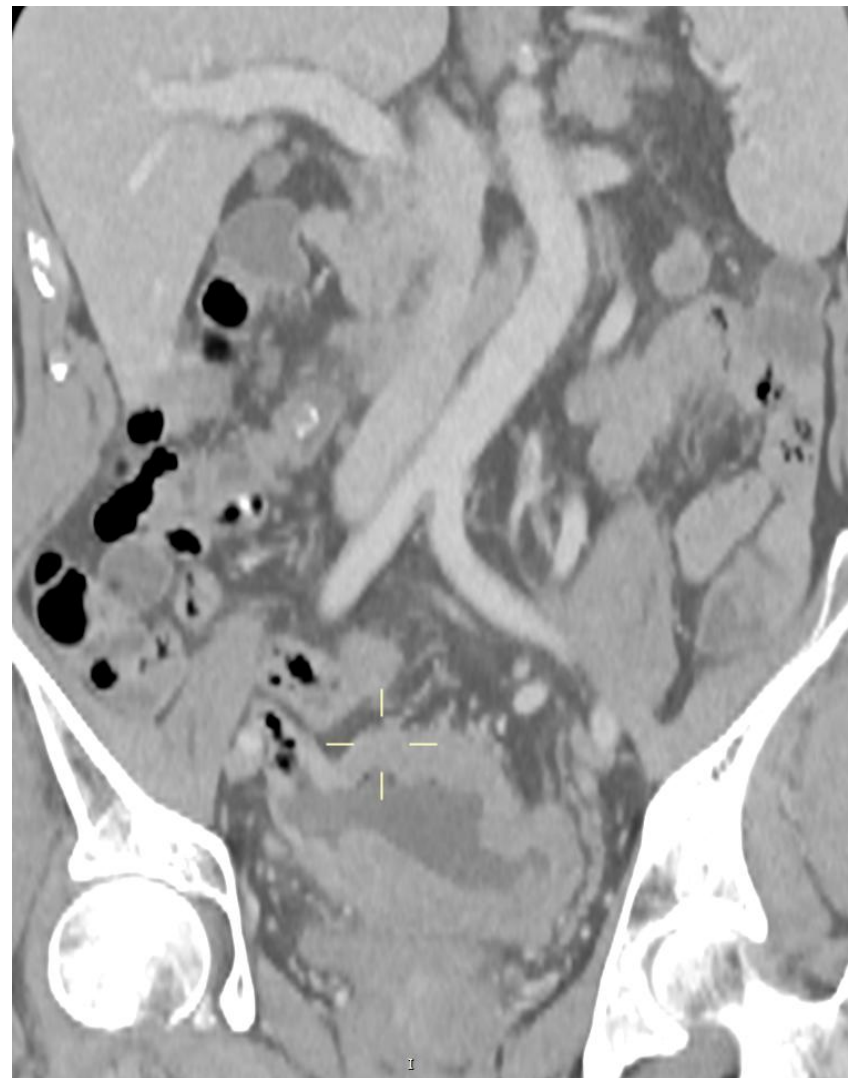

影像学表现

- 盆腔小肠旁不规则团块，局部与邻近肠管相通，内见肠内容物及气体密度影
- 增强呈轻-中度不均匀强化
- 与邻近乙状结肠分界不清，周围脂肪间隙模糊
- 邻近肠管未见明显肠梗阻征象
- 周围未见明显增大淋巴结

您的诊断？



An aerial photograph of a city skyline during sunset. The sky is filled with dramatic, colorful clouds in shades of orange, yellow, and blue. In the foreground, there are several tall, modern buildings with many windows, some of which are illuminated from within. To the right, a river flows through the city, bordered by green trees and a path. The overall scene is a vibrant and detailed urban landscape.

谢谢

THE SECOND AFFILIATED HOSPITAL OF NANJING MEDICAL UNIVERSITY
○○○○○